Upper Veins



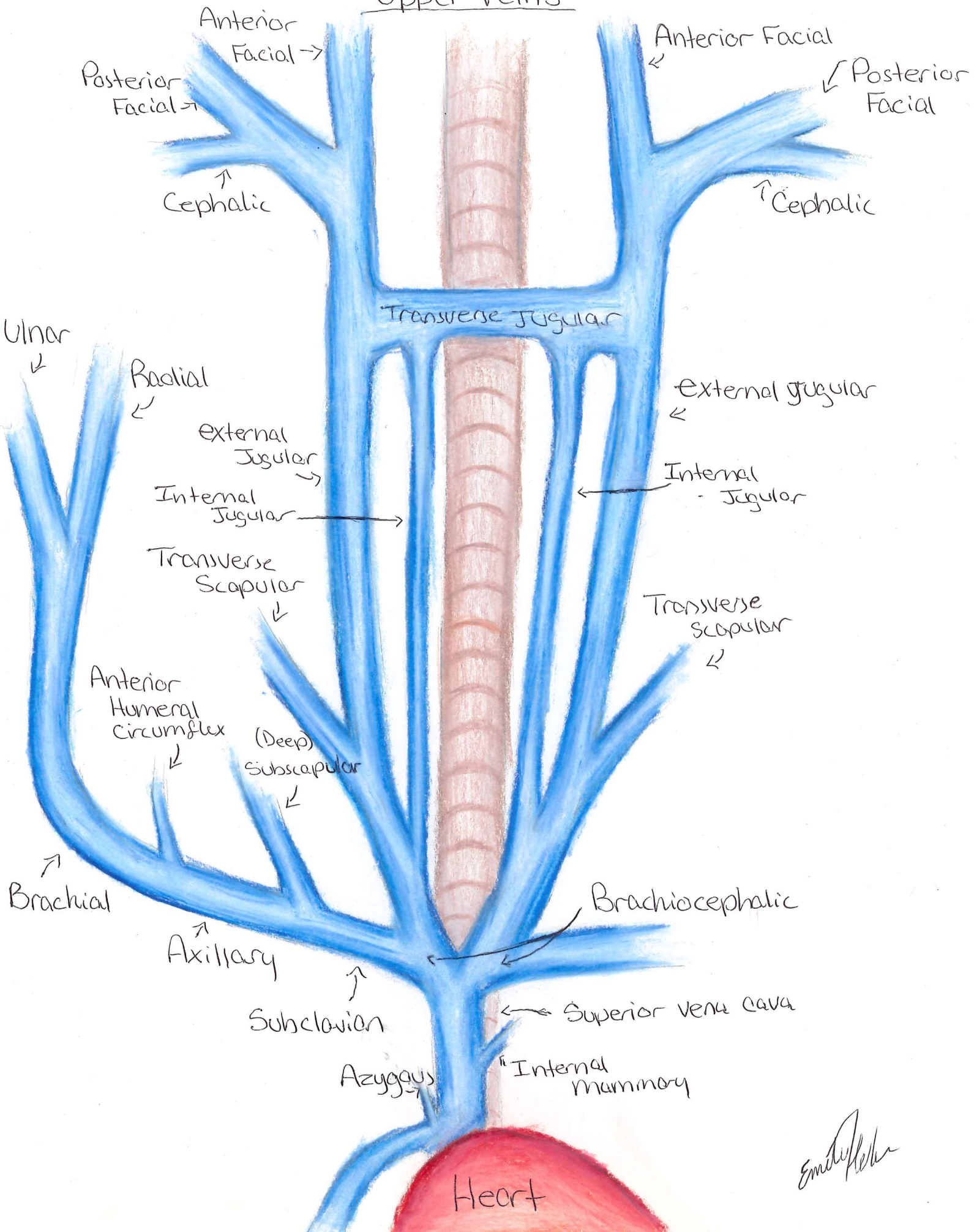

Emily Heller

Upper Arteries



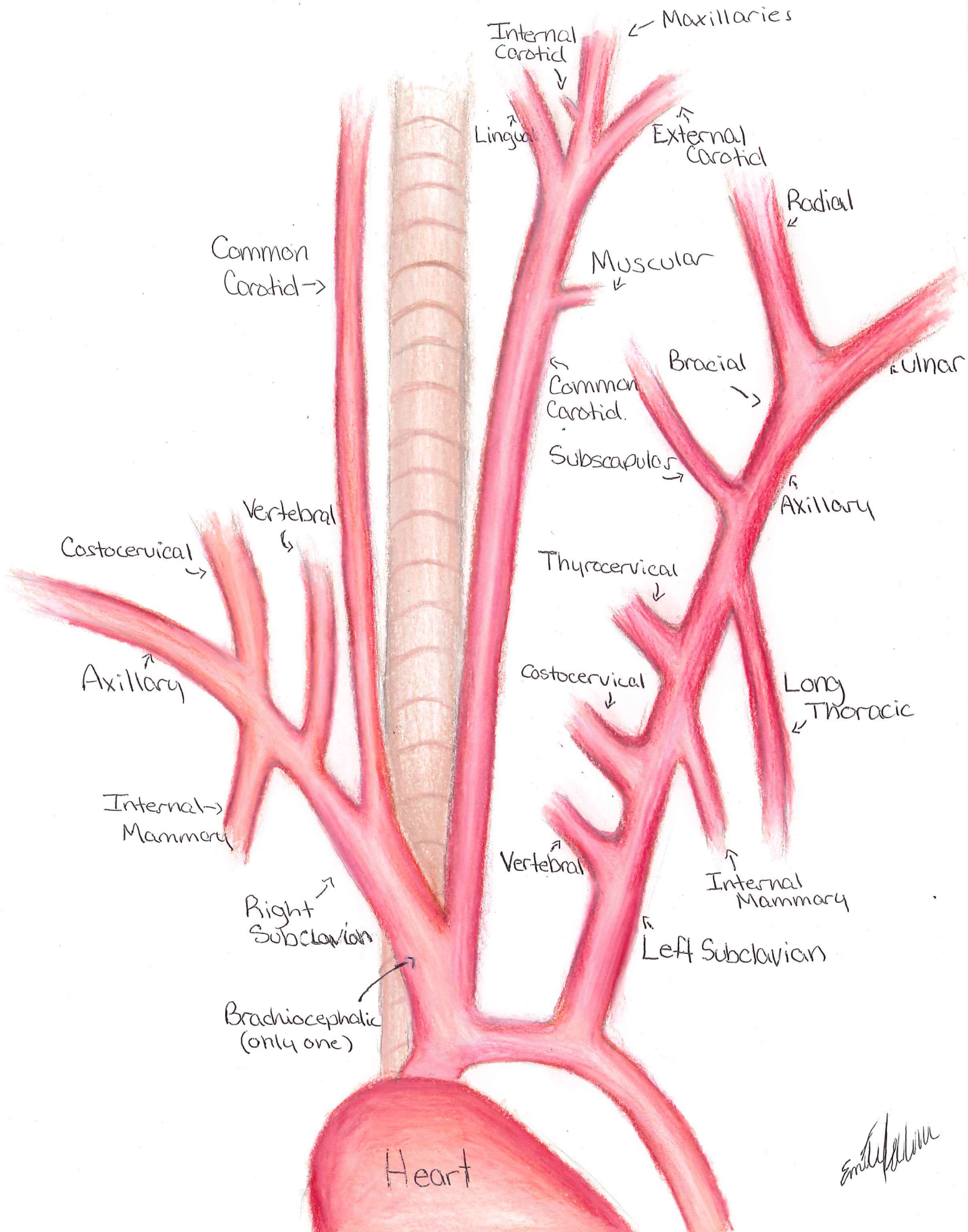

Smiley

Lower veins

Heart

Hepatic
↓

← Inferior
Vena
Cave

← Adrenolumbar



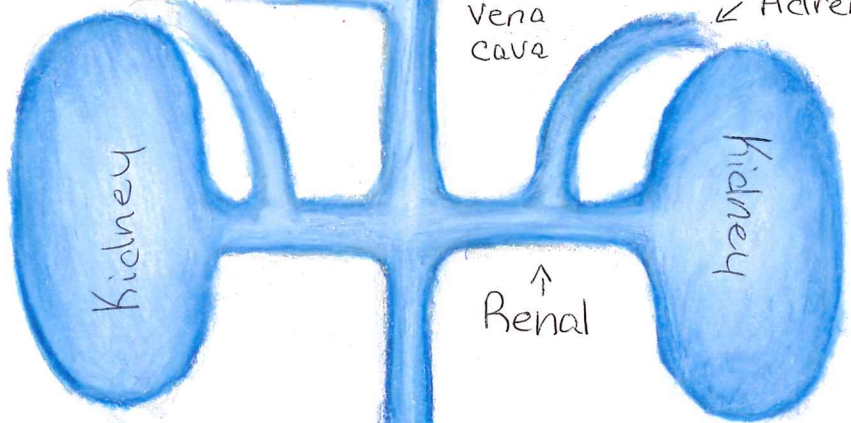

Kidney

Kidney

↑ Renal

↑ Genital

↑ Iliolumbar

External
Iliac ↓

Internal
Iliac
↓ ↓

Common
Iliac

↑ Lateral femoral

Femoral
↓

← Deep
Femoral →

← Muscular →

↑ Articular

Saphenous ↑

Ernst Keller

Lower Arteries

